

FIG 1

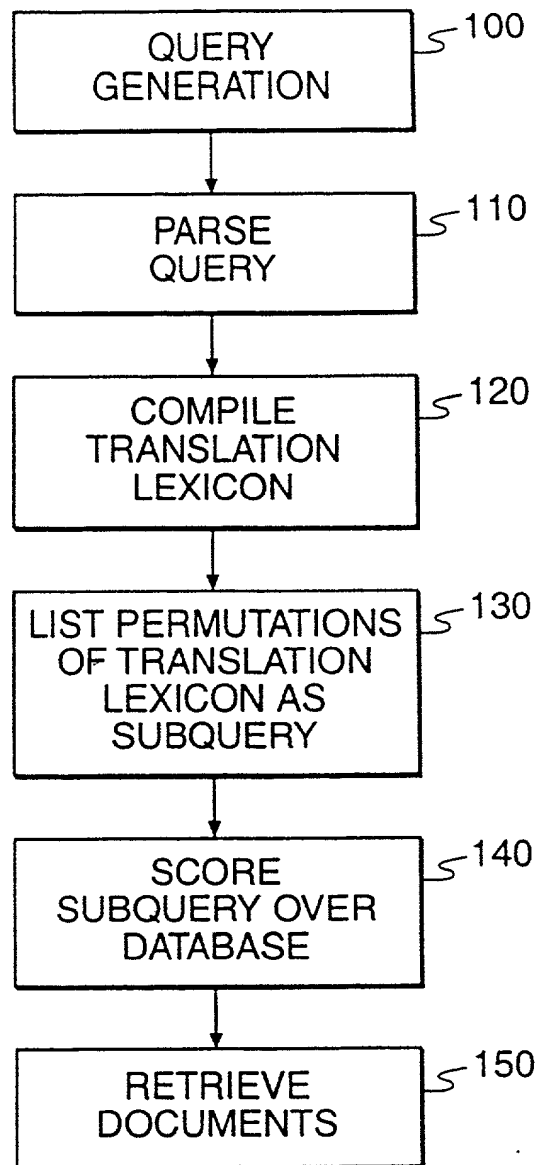

FIG 2

*
 # 1
 \#
 BW REPORT #22:
 \#
 \!
 -1 (PA VIEW) () T
 -1 (IS) () V
 -1 (COMPARED) () V
 -1 (TO) () P
 -1 (PREVIOUS EXAMINATION) () T
 -1 (DATED) () V
 -1 (10 22 91) () X
 \\$
 -1 (SURGICAL CLIP) () T
 -1 (ARE) () V
 -1 (AGAIN) () A
 -1 (SEEN) () V
 -1 (ALONG) () P
 -1 (RIGHT MEDIASTINUM) () T
 -1 (AND) () C
 -1 (RIGHT HILAR REGION) () T
 \\$
 -1 (ARE) () V
 -1 (NEW SURGICAL CLIP) () T
 -1 (IN) () P
 -1 (DISTRIBUTION) () T
 -1 (OF) () P
 -1 (CIRCUMFLEX ARTERY) () T
 -1 (AS WELL AS) () C
 -1 (4 INTACT STERNOTOMY WIRE) () T
 \\$
 -1 (IS) () V
 -1 (PERSISTENT INCREASED RIGHT PARAMEDIASTINAL OPACITY) () T
 -1 (POSSIBLY) () A
 -1 (RELATED) () V
 -1 (TO) () P
 -1 (PREVIOUS RADIATION THERAPY) () T
 \\$
 -1 (NEW PLATE LIKE OPACITY) () T
 -1 (ARE) () V
 -1 (SEEN) () V

FIG 3

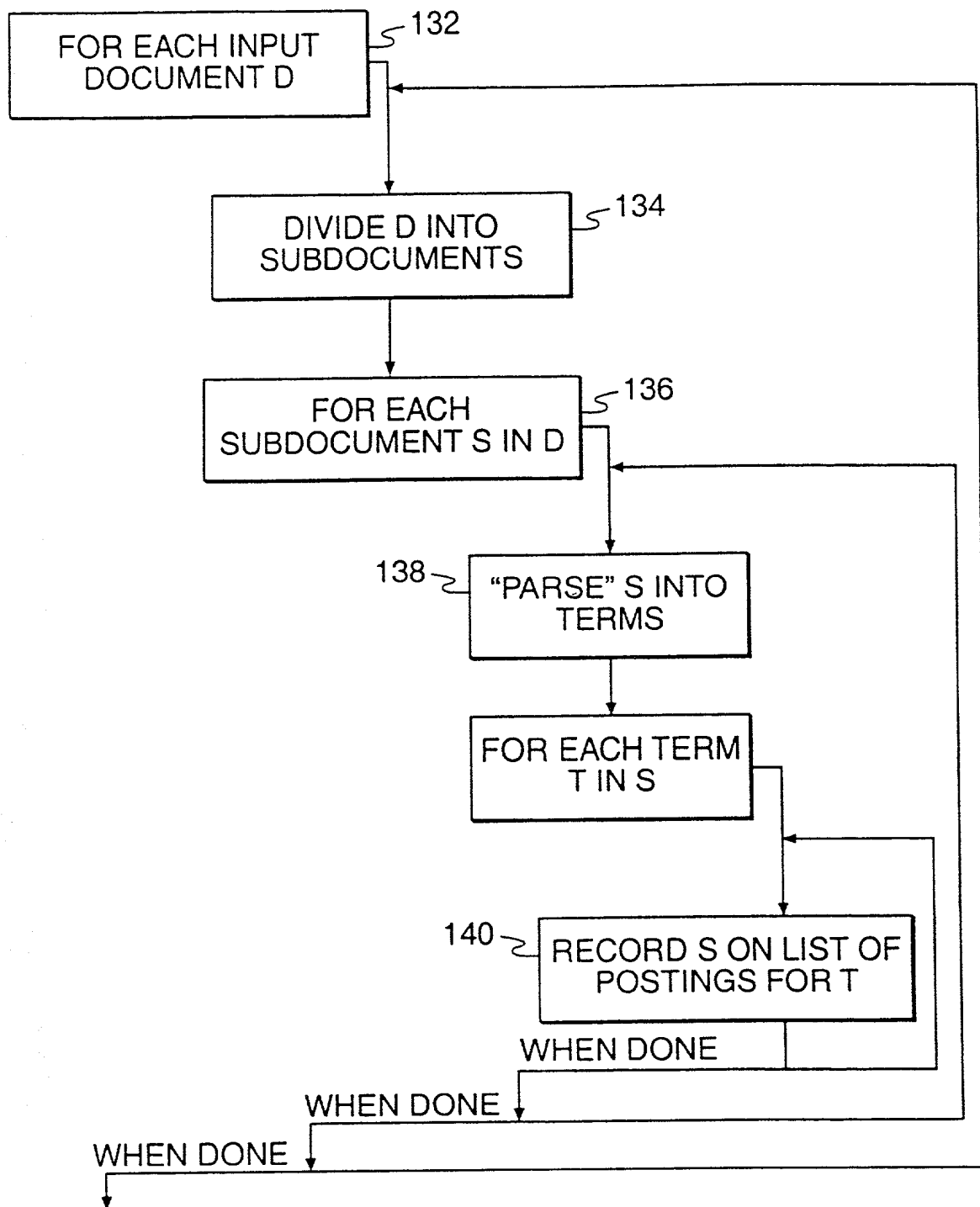

FIG 4

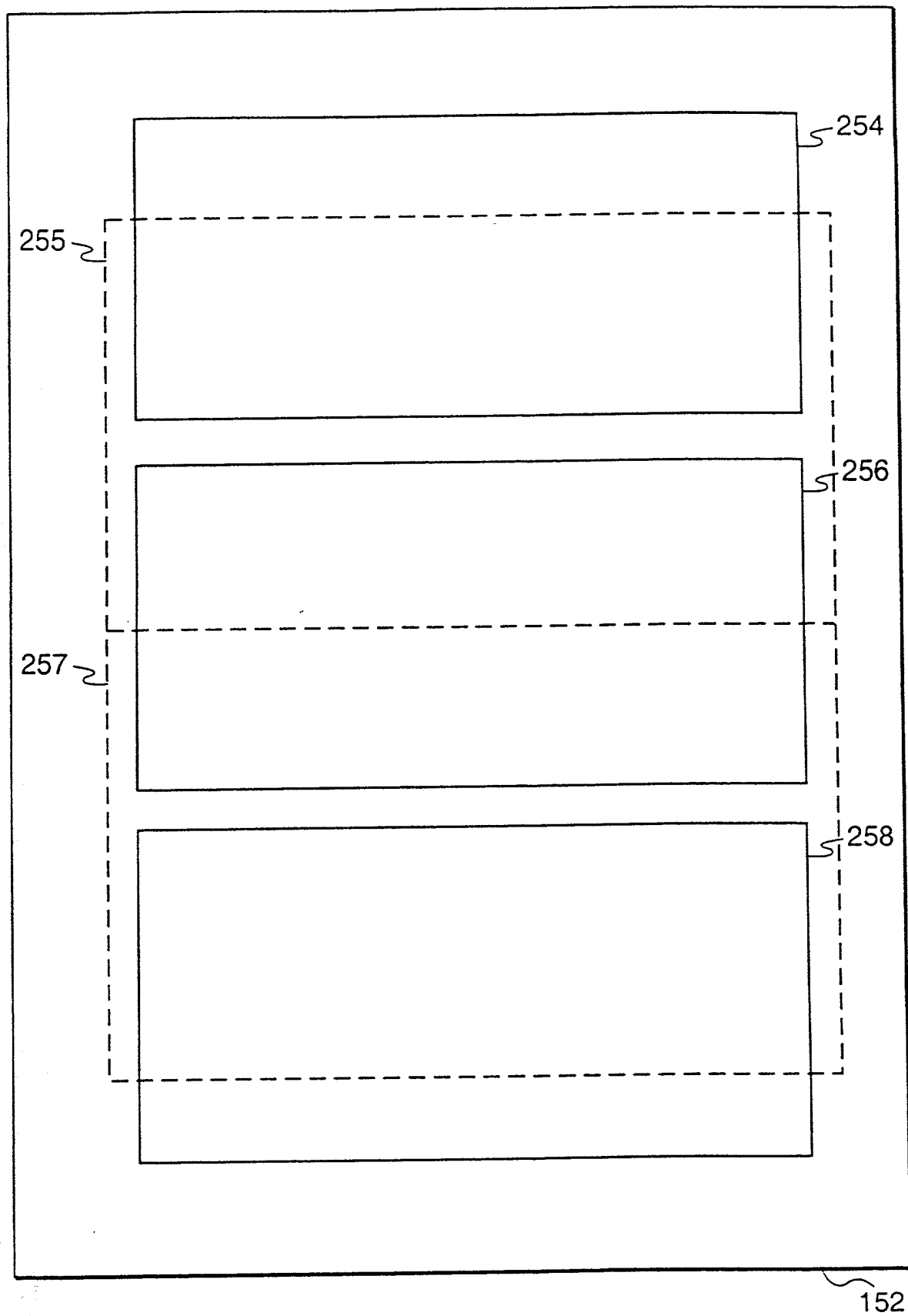

FIG 5

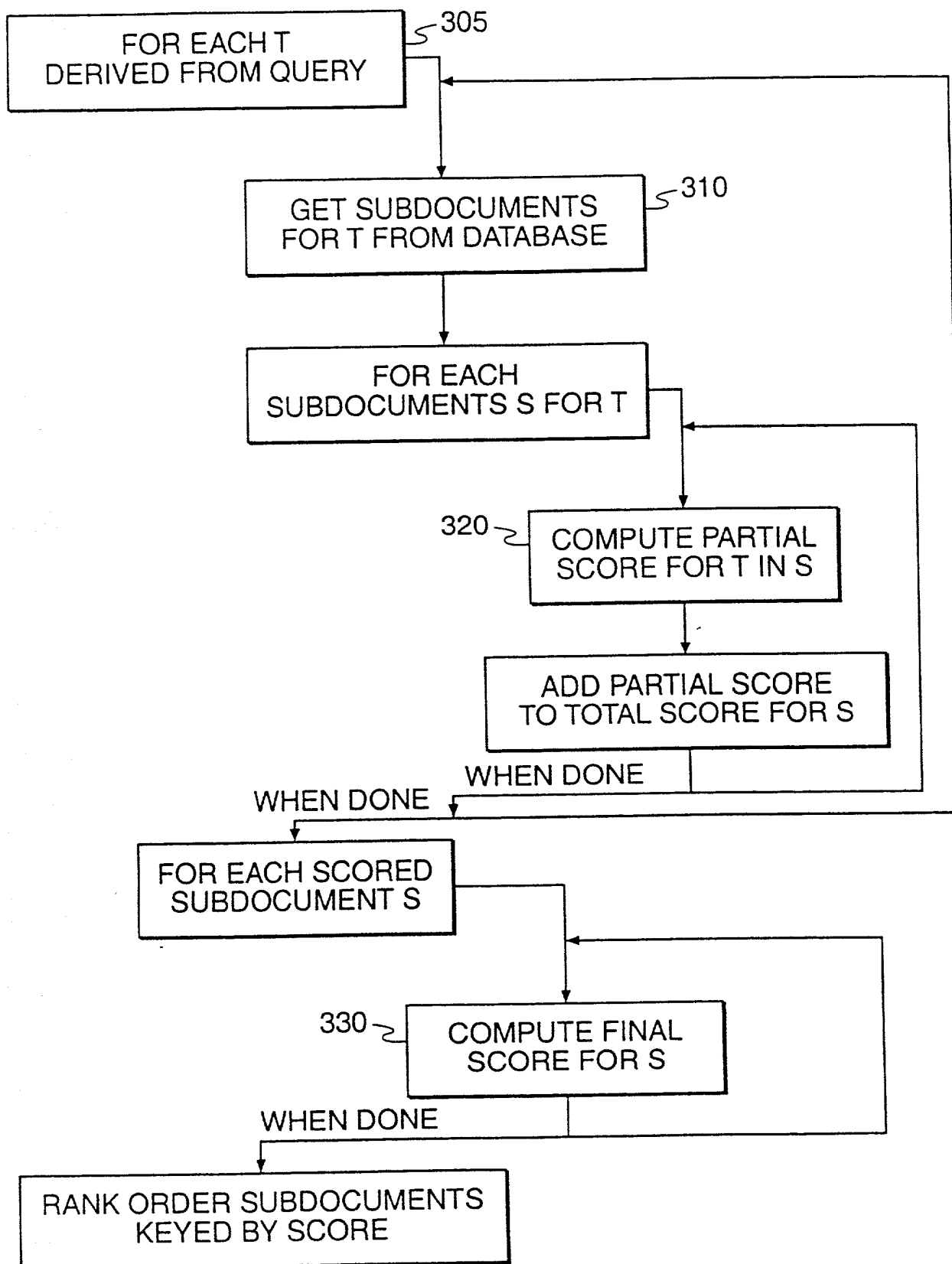

**FIG 6**

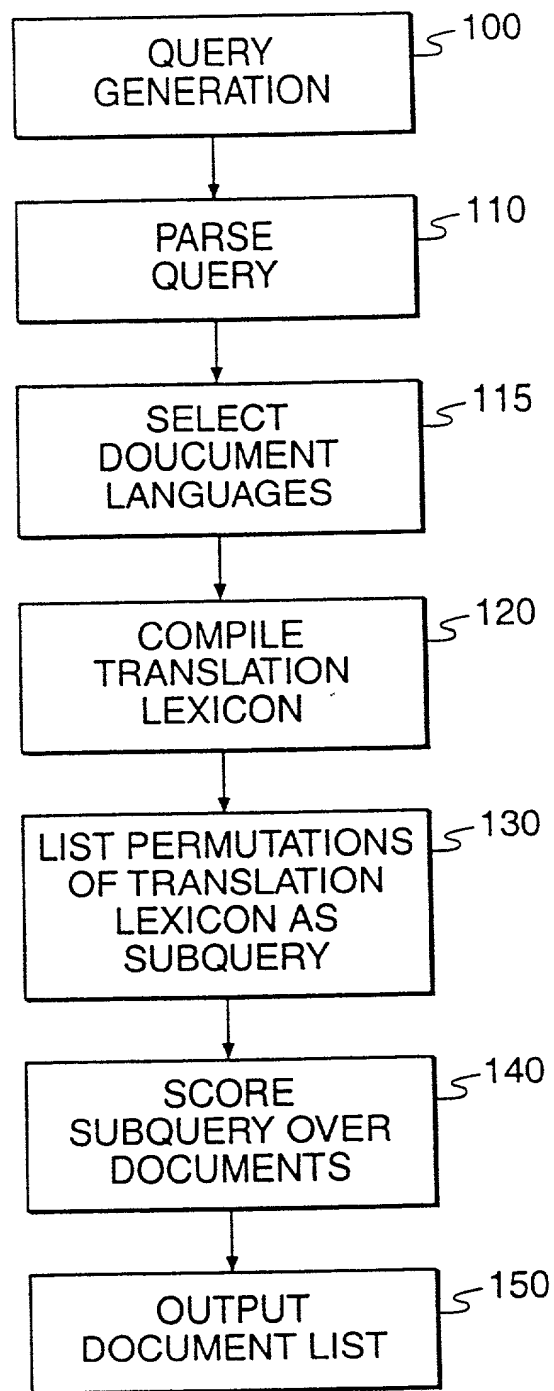

FIG 7